

SAI VIBRIONICS CASE HISTORIES FROM NEWSLETTERS

September 2010 – June 2013

21. SKIN – eczema, dry sores, acne, stings, bites, etc.

21.a. Eczema ^{2762...USA}

A 51 year-old woman came to see the practitioner because 15 years before, her doctor had diagnosed as eczema, an inflamed area on her left leg and foot that constantly itched. From that time, she had been plagued with intense irritation and dry cracks continually appearing and disappearing on the foot with liquid discharge. At times she could neither wear socks nor shoes. She had tried many creams and salves but nothing helped her condition. The practitioner gave her:

CC21.6 Eczema. First to be taken in water 6TD for 3 days, then in pills TDS.

The only improvement after 3 weeks was that the itching was a little less. After another month of taking the combo, there was a further 10% improvement. At this point, the patient was advised to make the combo in oil and apply it externally as well as take it orally.

A month later, **CC15.6 Sleep disorders** was added to the above combo because she could not sleep at night. Three months later, she reported that the itching and liquid discharge was reduced by 30%. Improvement continued over the next few months until 10 months from the start of the treatment, the eczema had gone and both the leg and foot had become normal.

This is another wonderful healing of God's 108 Combos. There is one point to be noted - whenever you are treating a skin problem like eczema, skin allergies or psoriasis, etc. it is advisable to give the appropriate combo externally in oil or a non-allergic powder like vibhuti or even rice flour if it is some sort of fungus or the eczema is wet, as well as internally at the start of the treatment. This will hasten the healing and give immediate relief to the patient.

21.b. Eczema and Facial Tumour ^{00744J...India}

A 45 year-old woman came to the practitioner to be treated for eczema that started in the right side of the neck and continued into the scalp. It was very itchy. Five months ago she had developed a lemon size tumor on her forehead with several tiny boils or lumps growing on it. For the past 5 years she had black pigmentation on parts of her body. She was anemic and very depressed, possibly because of the worry, discomfort and embarrassment due to her appearance. She had taken antibiotics and other allopathic treatment as well as *ayurvedic* treatment but without any success. The practitioner gave her:

CC2.3 Tumors & Growths + CC3.1 Heart tonic + CC12.1 Immunity + CC15.1 Mental & Emotional tonic + CC21.2 Skin infections + CC21.3 Skin allergy + CC21.6 Eczema ...TDS for a month.

The patient returned after 20 days and reported the lumps on the tumor had disappeared and she was feeling more cheerful. Two months later, the size of the tumor had reduced by 50% and the eczema by 20%. Treatment was continued. After a further three months only tiny scales were now visible and her depression was a thing of the past. Treatment continued for a further 2 months after which the patient reported complete recovery, except for the black pigmentation which did not improve.

21.c. Skin Allergy with Infection ^{01414...India}

A 2 year old boy was brought to the practitioner with skin allergy, covering the whole of his body. There was infection and itching all over. For the past 4 - 5 months, on the advice of their doctor, the parents had applied a variety of creams to the skin and consumed allopathic medicines but without any improvement. The mother then contacted a homoeopathic clinic to see if they could help. After examining the child's skin, they promised her that they could cure the boy within 2-3 years at a cost of Rs 18,000. The parents could not afford such a high amount; so their last resort was Sai Vibrionics. The boy was given:

CC21.2 Skin infections + CC21.3 Skin allergies...QDS.

In one week, the skin became dry. This was a good sign so the mother was told to continue with the same medicine. In a further 15 days the skin was 90% clear. The mother remarked that it was unbelievable! She was told to continue to give the same combo at the reduced dosage of TDS for another 15 days. Thereafter the boy was completely cured and both the child and parents are very happy.

21.d. Vitiligo or Leucoderma ^{2763 ...India}

A male patient aged 48 came to the practitioner because he was suffering from a skin disease marked by the gradual loss of pigment that produced white patches on the face and on some parts of the body. He was given:

CC21.2 Skin infections + CC15.1 Mental & Emotional tonic...TDS

In two months, the white patches were found to be fading. To improve the general health of the patient **CC12.1 Adult tonic** was added to the above combo. After another two months, the white spots had further decreased in size and in another two months, they had completely disappeared. The combos continued to be given at reduced dosage so as to ensure that the disease would not return.

With God's Grace this is wonderful healing of a disease that is very difficult to eradicate.

21.e. Angioma in an Infant ^{2640...India}

A baby, aged four months, was brought for treatment of a large Angioma which no allopathic doctor would treat since the child was very young. As he was very weak, the doctors could not do surgery until after the baby was one year old. The child had a fever, a cold and a cough and was very weak when he was brought to the practitioner who is also an allopathic family physician. The child was put on the following combo:

#1. CC9.2 Infections acute + CC19.2 Respiratory allergies + CC19.6 Cough chronic + NM6

Calming: 2 pills dissolved in half cup water (boiled and cooled)...TDS. Practitioner gave the first dose. The family was advised to give the remedy in water until the baby was 9 months old. After that the pills were directly put in baby's mouth. After the acute problems were over, the following combo was given:

#2. NM6 Calming + NM27 Skin + NM113 Inflammation + SR293 Gunpowder + SR528 Skin + SR576 Tumors...BD

After 6 months of treatment, the tumor has disappeared in many places and it has become one with the skin...very beautiful and awesome case. The baby is now 30 months old and has completely healed. The skin has a few pigments but nothing to worry. The child is hale and hearty. The same combo continues to be given today.



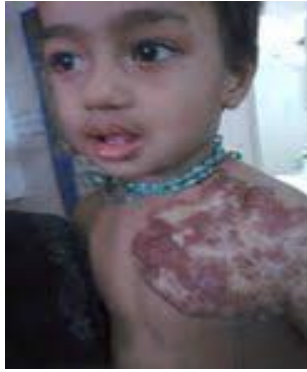

After 6 months of treatment



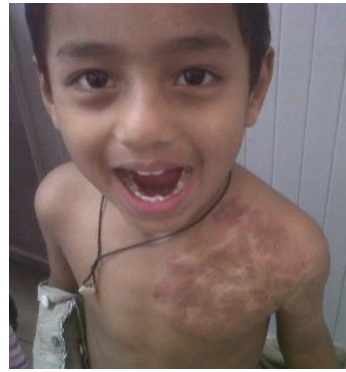

After 2 years of treatment

21.f. Acne ^{2799...UK}

A male patient aged 21 came to see the practitioner because he had been suffering from acne for five years. It was all over his face and back. The following treatment was given:

NM2 Blood + NM6 Calming + NM36 War + NM37 Acidity + NM61 Acne + SR293 Gunpowder + SR309 Pulsatilla 30C + SR329 Crab Apple + SR342 Antim Crud + Echinacea (30C) from homoeopathic store...TDS

In two weeks, on his next visit to the practitioner, the acne was 50% better. He continued to take the medicine. In another two months, the acne had completely gone but the practitioner told him to take the combo for a further six months at a reduced dosage to safeguard any reoccurrence and he has never been troubled with the problem again.

21.g. Infected Sebaceous Cysts ^{01389J...India}

The practitioner's son was always scratching his head and had a lot of dandruff. It was only when all his hair was shaved off that the source of the irritation could be seen: his whole head was a mass of what looked like lots of blisters joined together. These were really swollen, infected and oily cysts that had formed through matter secreted by the sebaceous glands of the head, and if left untreated, they could cause a blockage to the glands and a lot of discomfort. He was given:

CC14.1 Male tonic + CC15.1 Mental & Emotional tonic + CC21.3 Skin allergies + CC21.7 Fungus...6 times between 5 pm and 11 pm and 2 times next morning.

Upon inspecting the scalp at 11 am next day, it could be seen that 95% of the swelling had gone. The boy continued to take the above combo TDS for 10 days. After that, small cysts had reformed on the scalp but without swelling. So the combo was changed to the following:

CC11.1 Hair tonic + CC11.2 Hair problems + CC14.1 Male tonic + CC15.1 Mental & Emotional tonic...TDS for a further 10 days.

Some dry, flaky dandruff is still left but the infection itself has gone. No other treatment was given except to use a medicated anti-dandruff shampoo.

If using Sai Ram Potentiser, give: NM12 Combination-12 + NM36 War + NM72 Cleansing + NM84 Hair Tonic + NM114 Inflammation + BR17 Male + SR250 Psorinum + SR264 Silicea (30C) + SR280 Calc Carb + SR292 Graphites + SR294 Hepar Sulph (30C) + SR351 Kali Carb + SR546 Baryta Carb.

21.h. Hospital Virus, Chronic Food and Latex Allergies 2802...UK

A dentist aged 25 working in a hospital contacted the practitioner because he could not clear a virus he had caught at work. This caused diarrhea and tiredness with a heavy feeling in the head. He also had allergy to nuts and chickpeas. In addition, latex gloves which he was obliged to wear at his work, caused his hands to be itchy. The practitioner posted the following combos to him:

#1. CC9.2 Infections acute + CC4.6 Diarrhea + CC19.2 Respiratory allergies + CC19.5 Sinusitis....6TD for the virus.

#2. CC21.3 Skin allergies + CC4.10 Indigestion + CC4.2 Liver & Gallbladder tonic + CC15.1 Mental & Emotional tonic...TDS for the chronic allergies.

The two combos to be taken separately during the day. Two months later he reported the pills were amazing: his diarrhea was better in 3 days and soon stopped completely. His digestion was much better and he was now able to eat chickpeas. His hands were not itching so much from the latex gloves. Three more bottles were posted to him of Combo #2 and he was told to reduce the remedy when his condition was stable. The practitioner has reported that he is now quite well.

If using a Sai Ram Potentiser give: #1. NM36 War + NM62 Allergy-B + NM80 Gastro + BR13 Allergy + BR14 Lung + BR15 Sinus. #2. NM27 Skin-D + NM29 SUFI + NM102 Skin Itch + BR9 Digestion + SR528 Skin

21.i. Chronic Eczema 10364...India

This practitioner aged 55 years treated himself for chronic eczema that he had for 8 years. It was below the abdomen and all over his legs. He had taken allopathic medicines but received only temporary relief. So, he took the following:

CC12.1 Adult tonic + CC15.1 Mental & Emotional tonic + CC21.6 Eczema...TDS

His symptoms have gone completely. He wants us to know that after qualifying as a vibrionics practitioner four years ago, the medical expenses of his entire family have dashed to zero! During this time, he has also been practicing with SSS VIP Medicare ambulance.